

# Human/Animal Bone Comparison Photos;

Photos from Bone Presentation by  
Dr. Weathermon of U of Wyoming

[rikw@uwyo.edu](mailto:rikw@uwyo.edu)

(PP by Marcia McMahon 0913)

# Helpful Websites & Books

- Boneclones.com
- Skeleton.org
- Human and Non-human Bone Identification: a Concise Field Guide; Diane France (Necrosearch)
- Human Bone Manual; Tim White

# Femurs-Human Right; Bear left



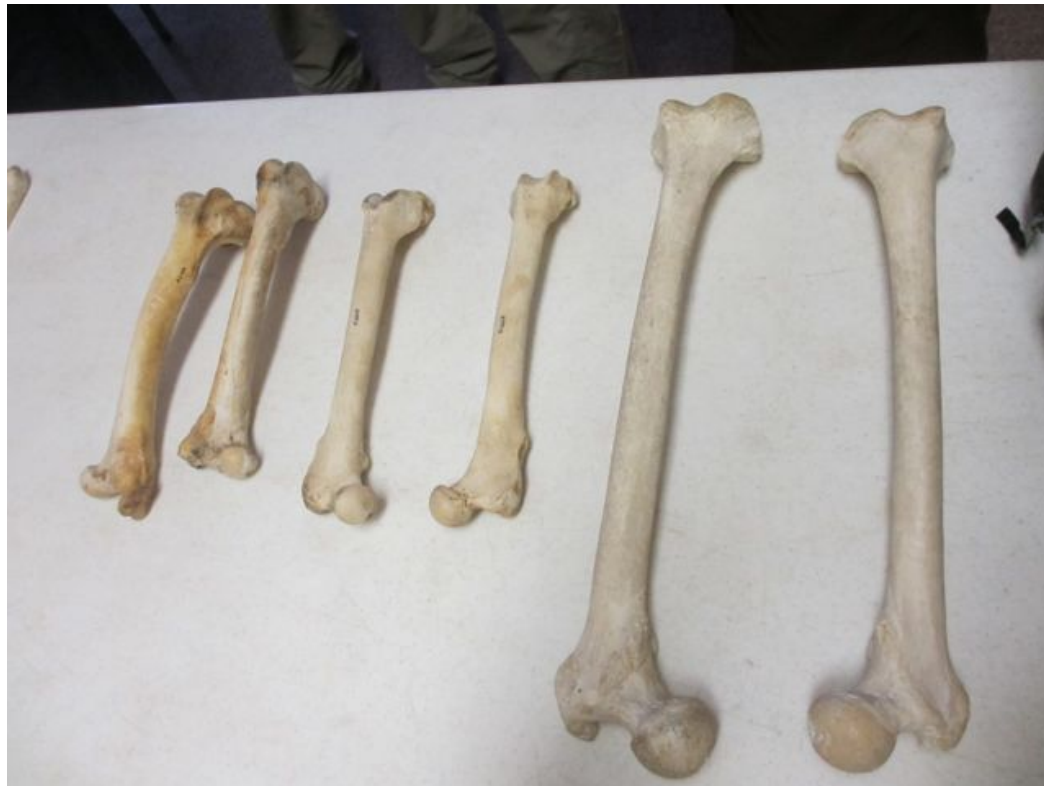

# Tibias & Fibulas: Bear Left; Human right.



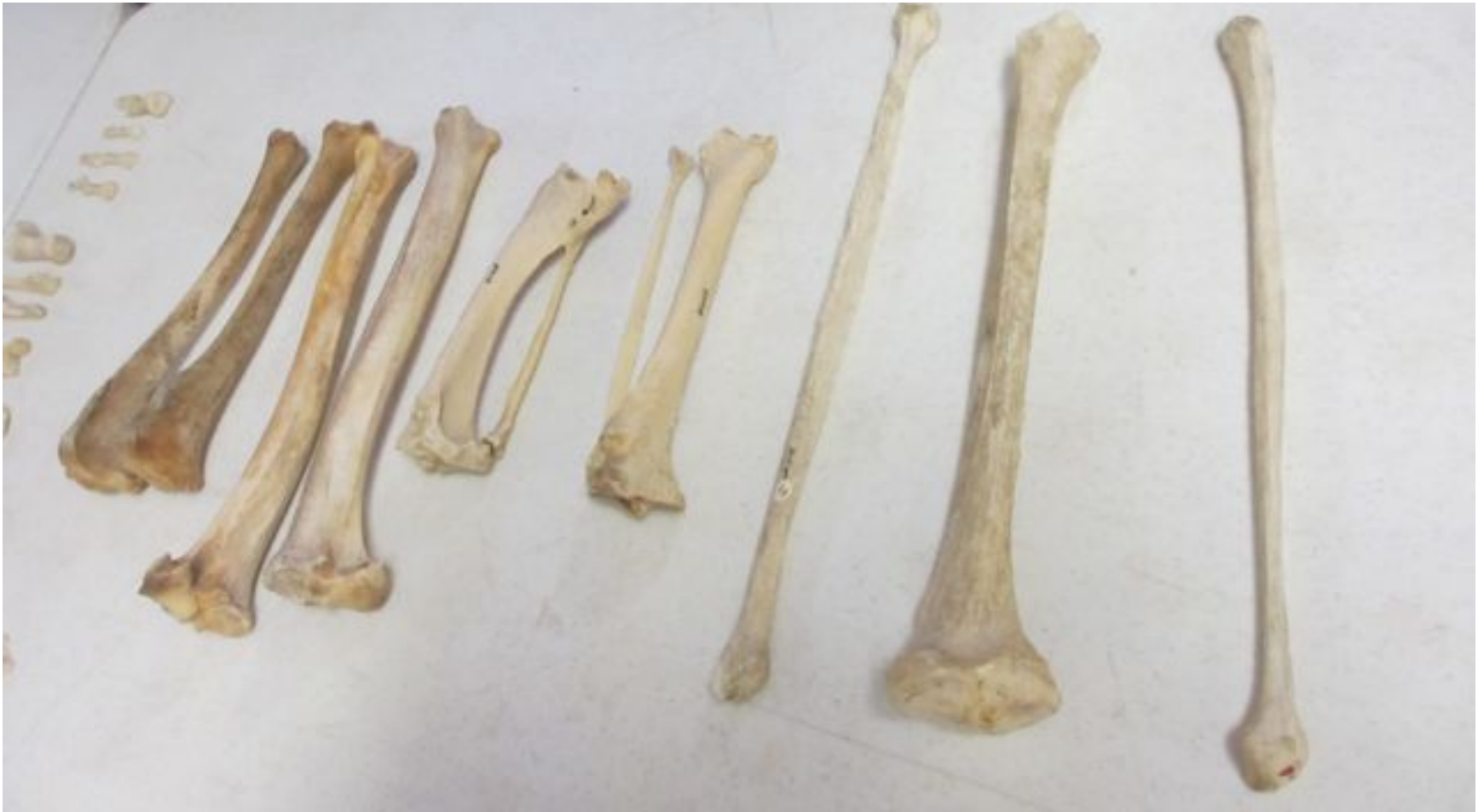

# Head of Tibia



Human left; Animal right



# Notch in Animal Bone (not in human)





Human left, Bear right





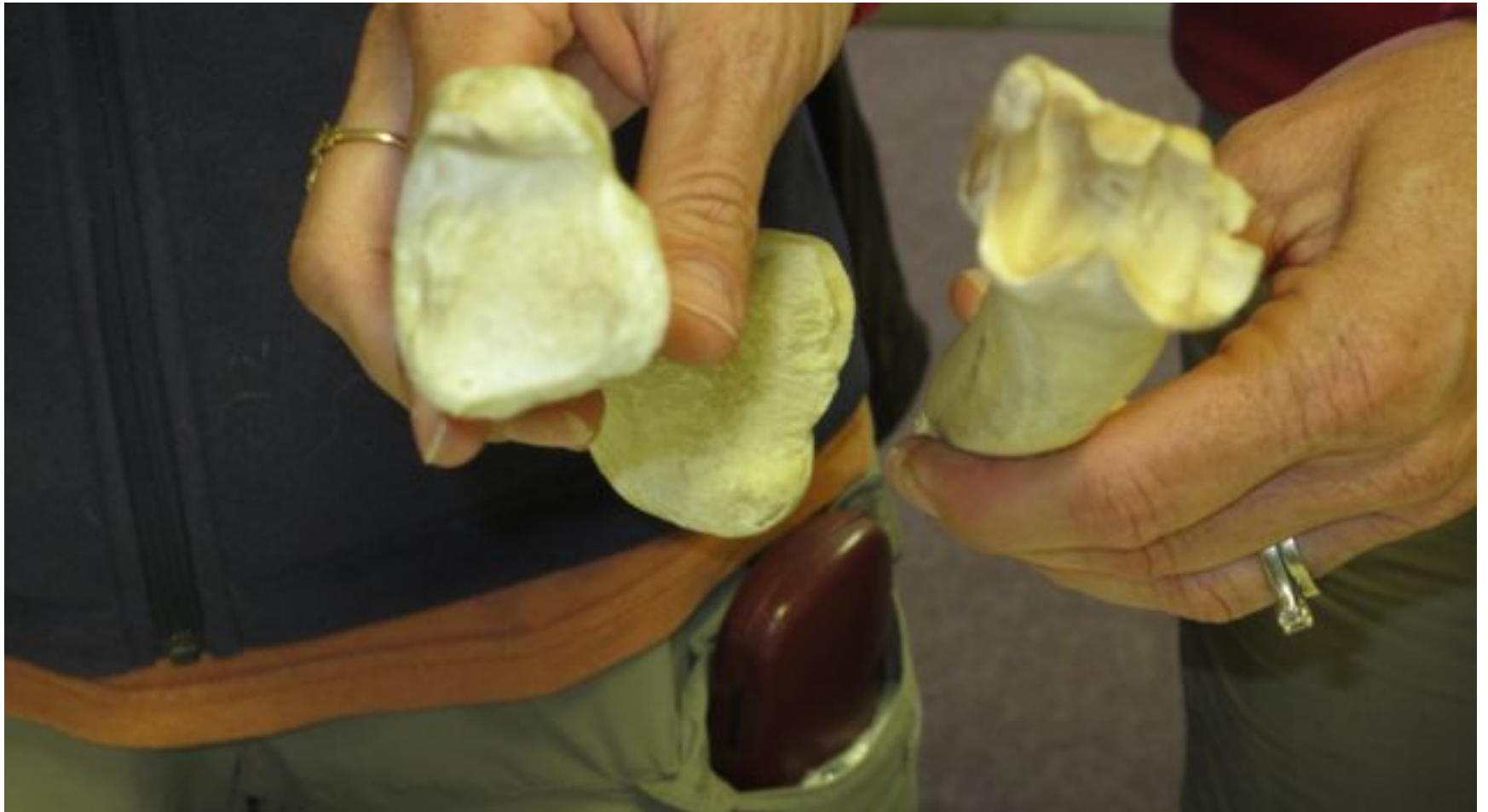

Heels; Human right; bear left

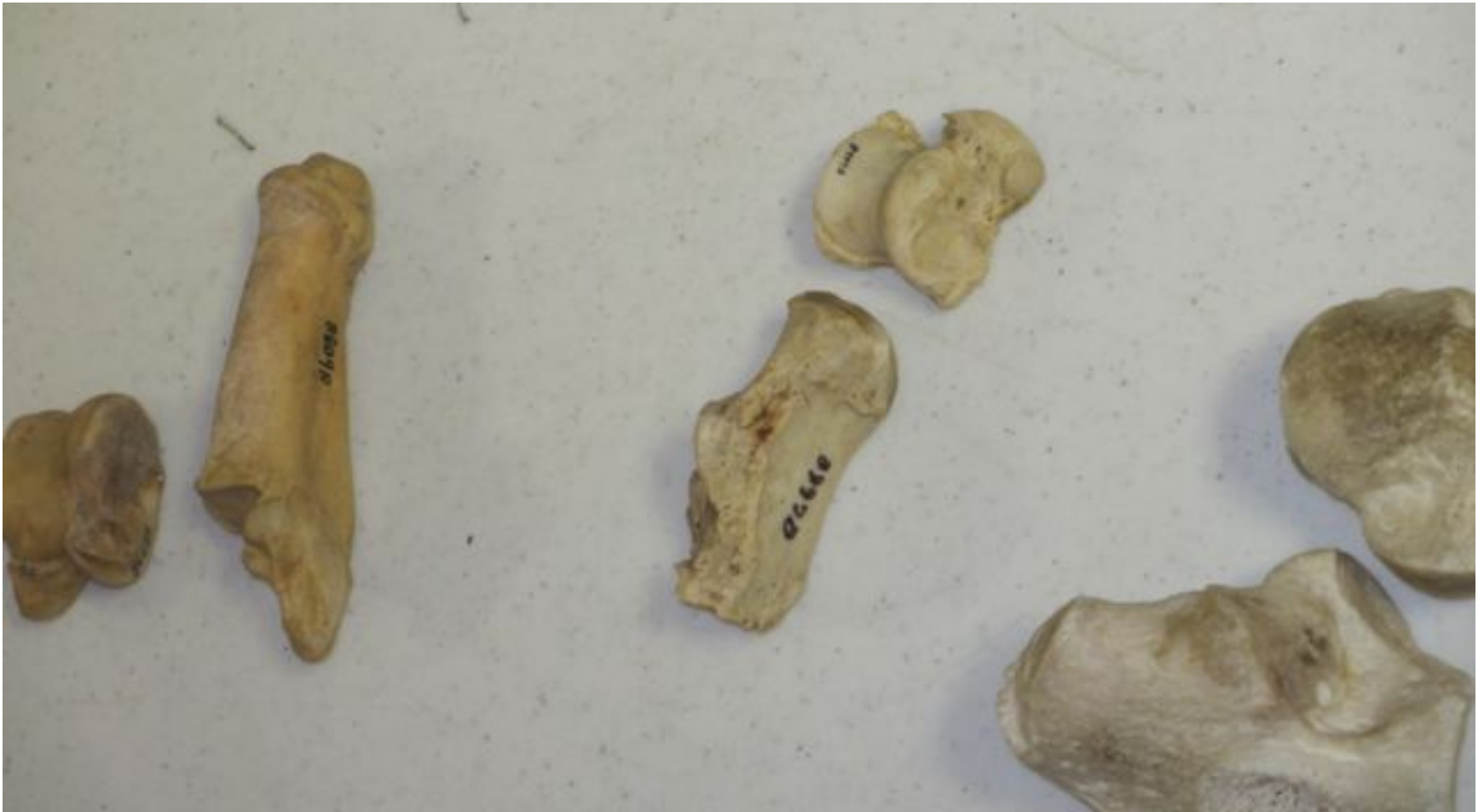

# Foot-Phalanges and Metatarsals



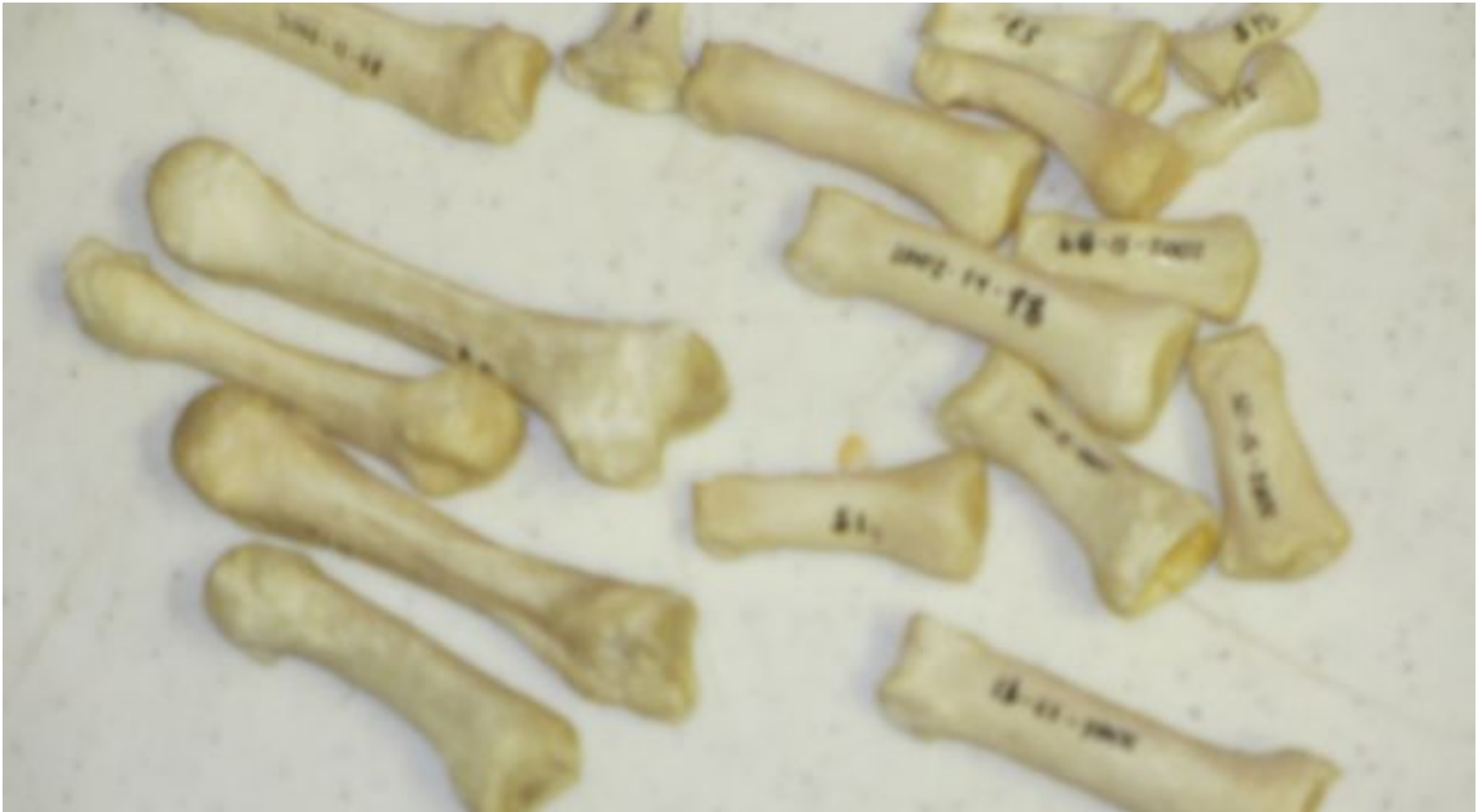

# Foot Diagram

Side View of Foot Bones



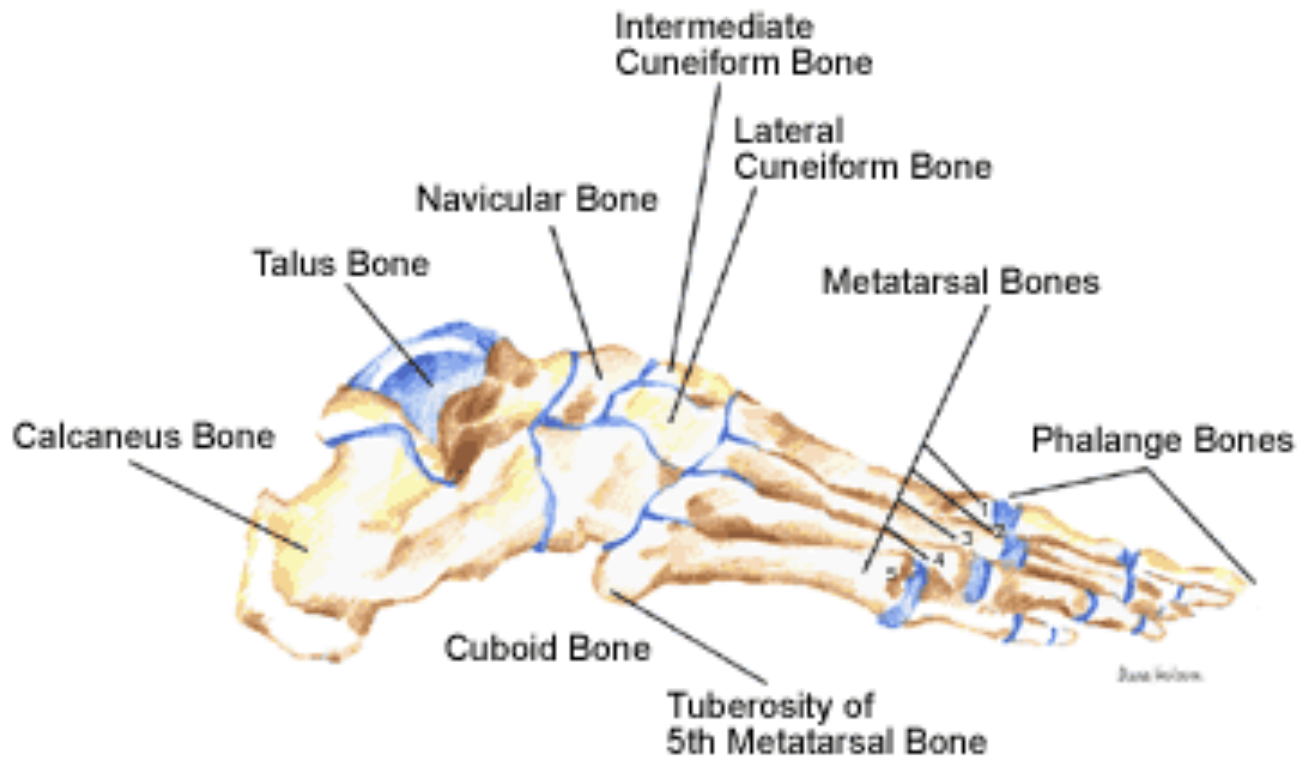

# Human foot bones



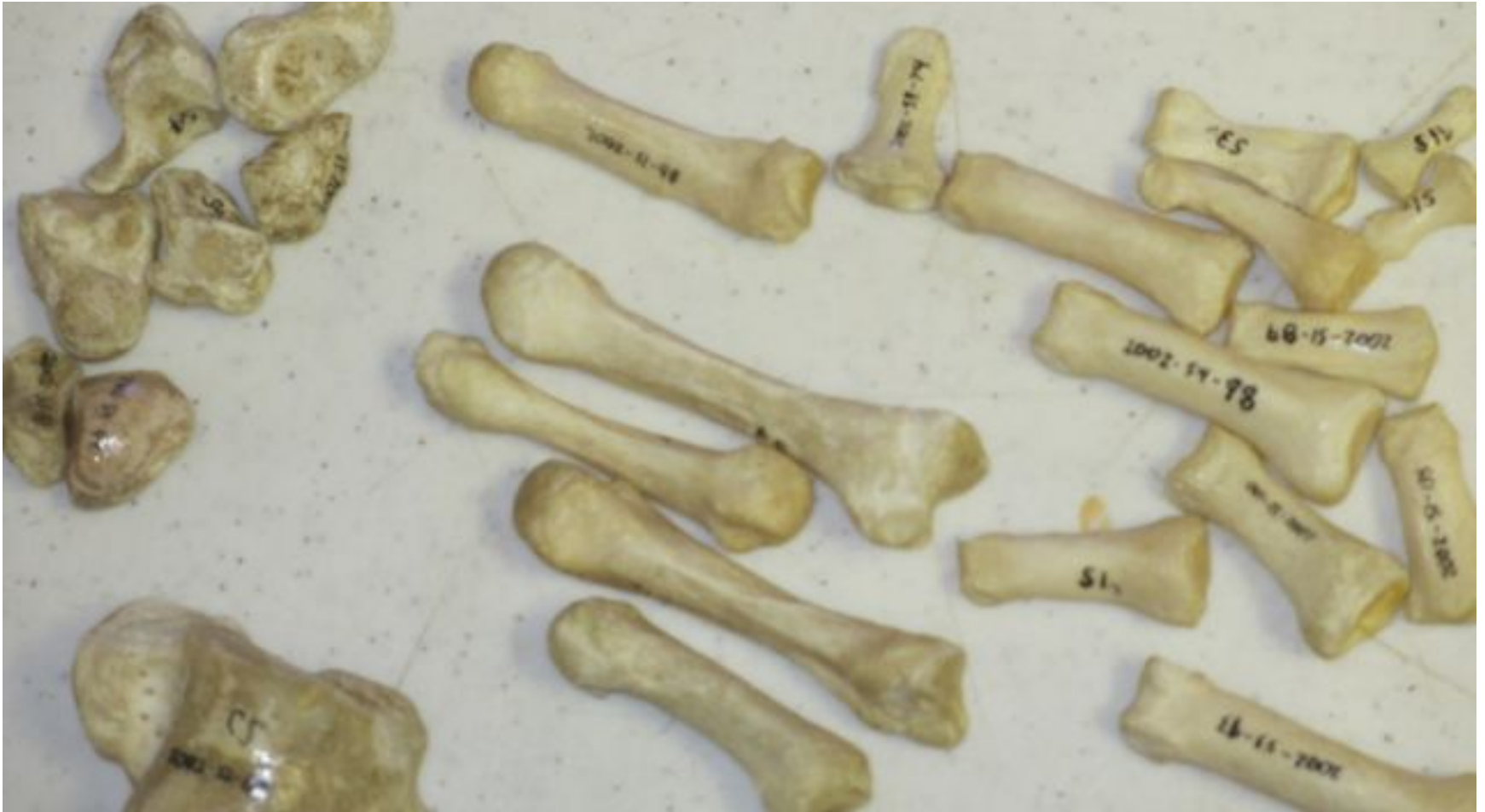

# Human metacarpals







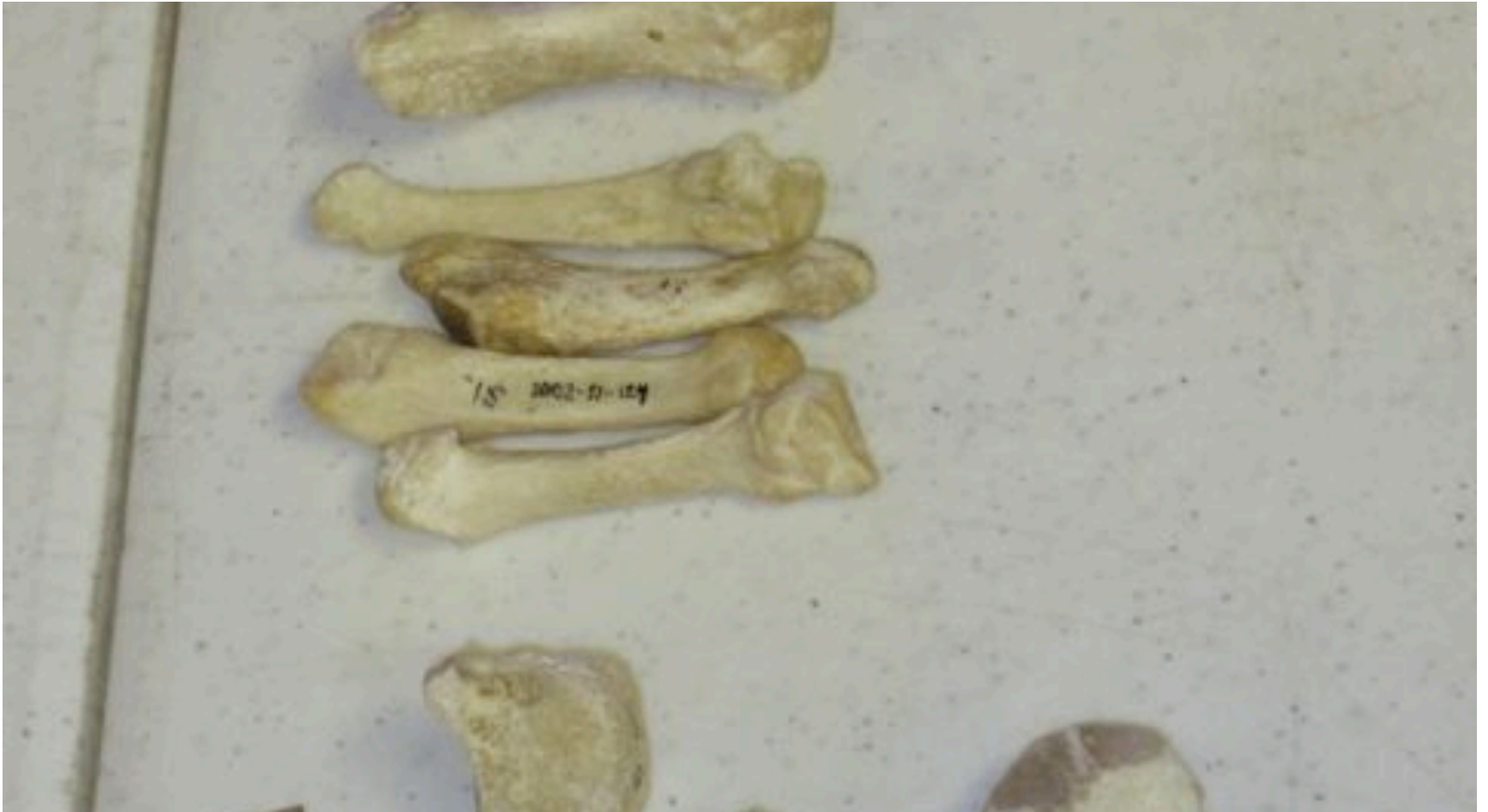

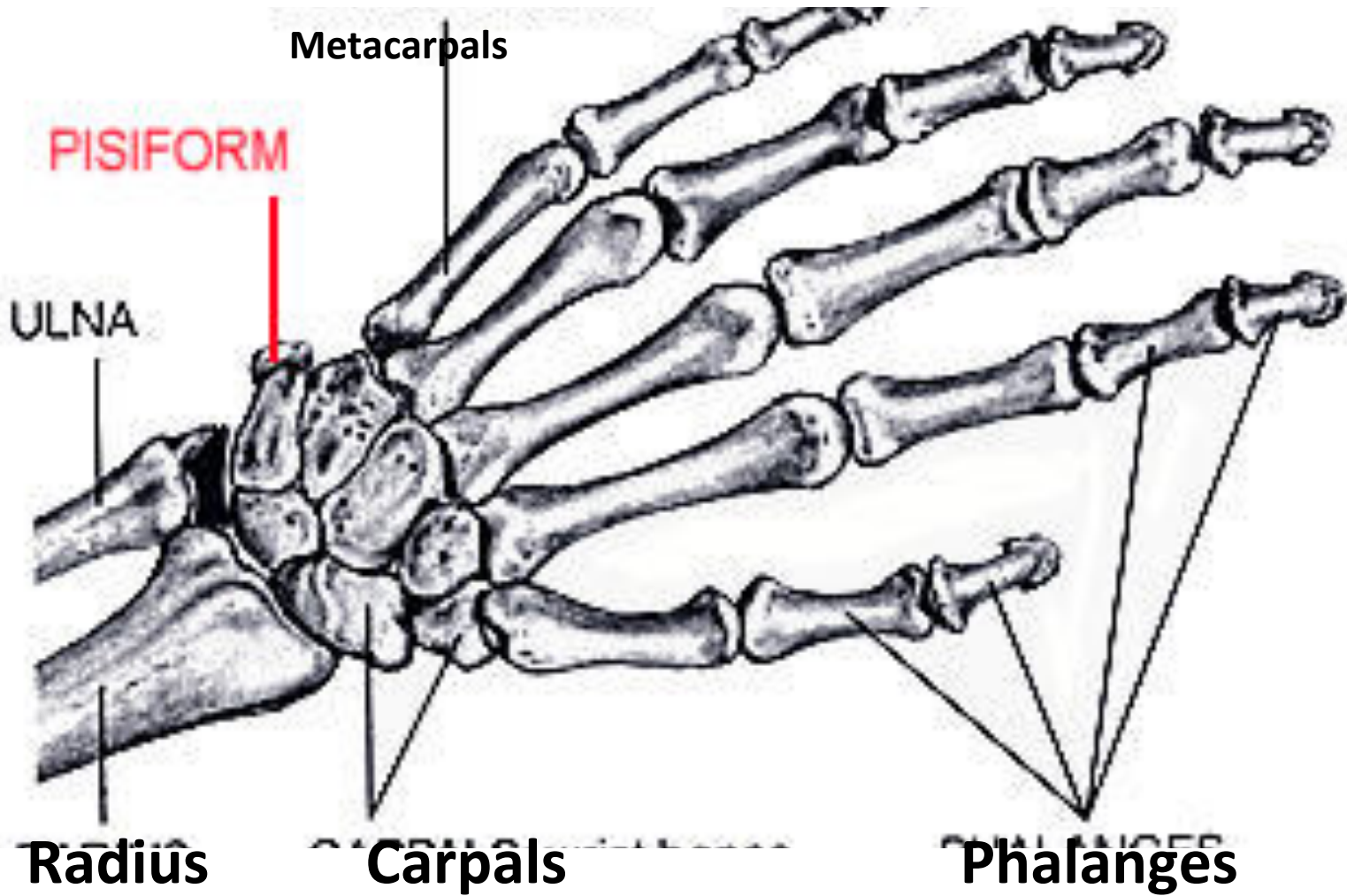

# Phalanges and metacarpals





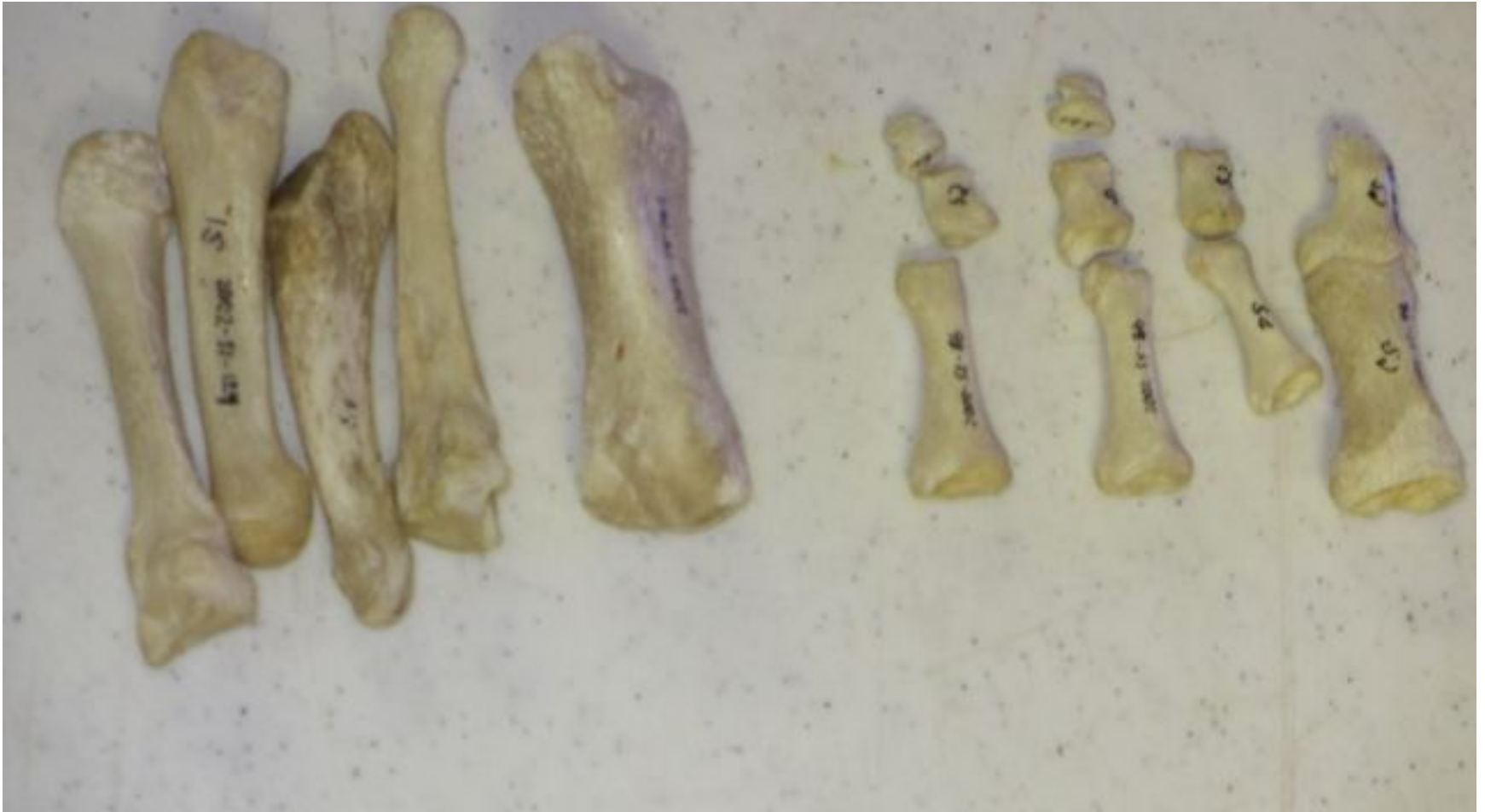

Animal left; human right



# Human rib bones



# Clavicle diagram



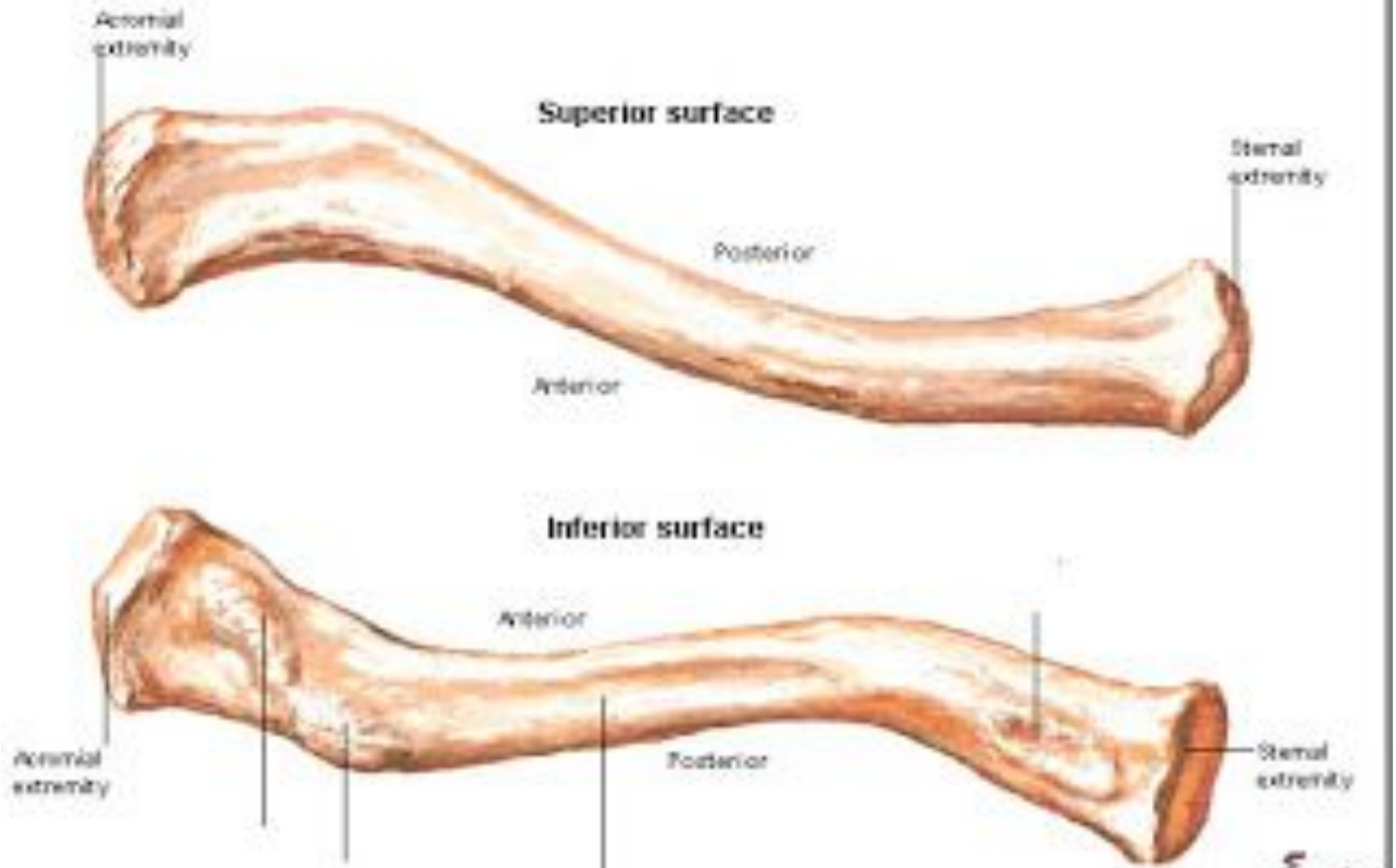

# Clavicle







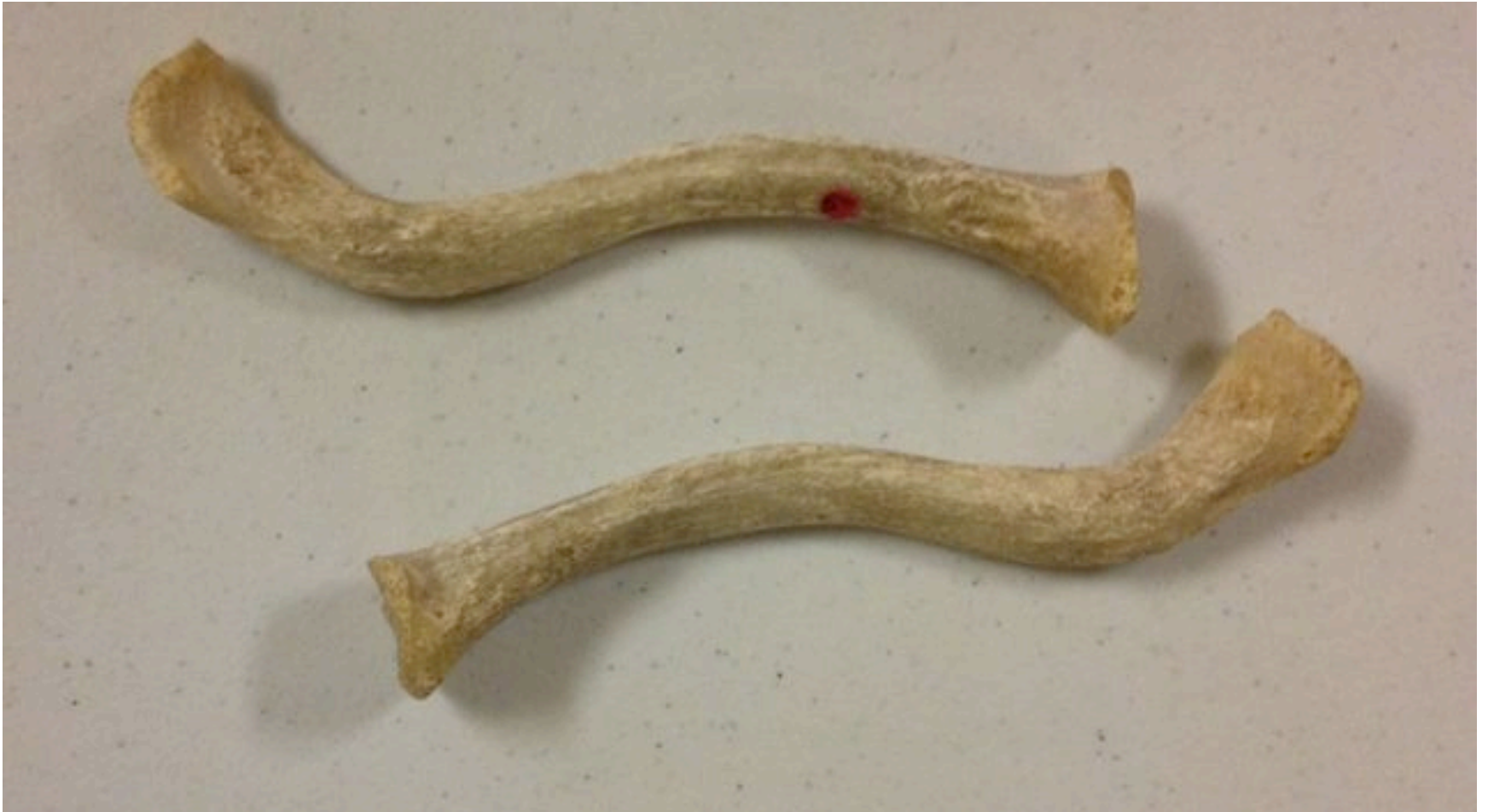

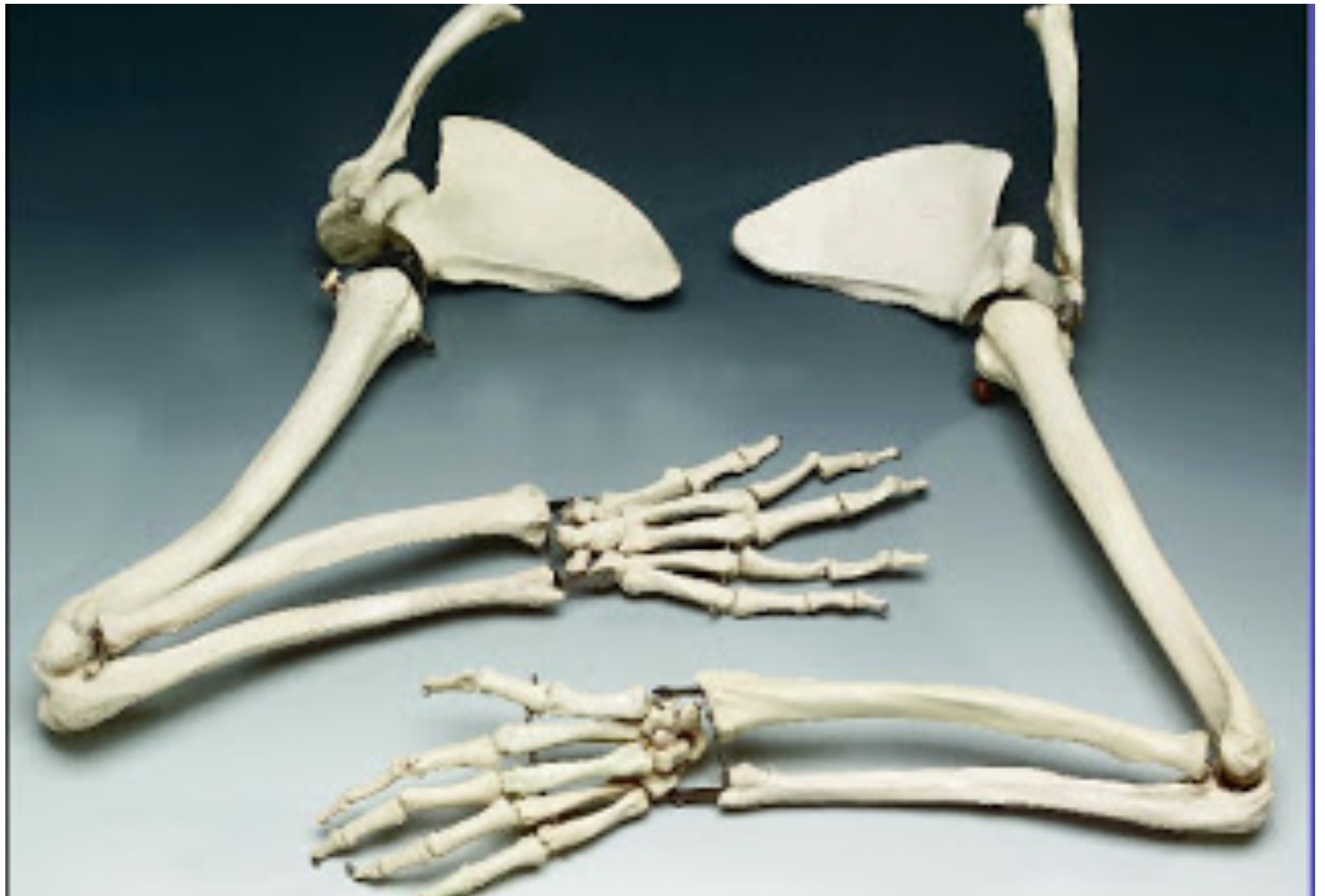

# Human Ulna and Radius





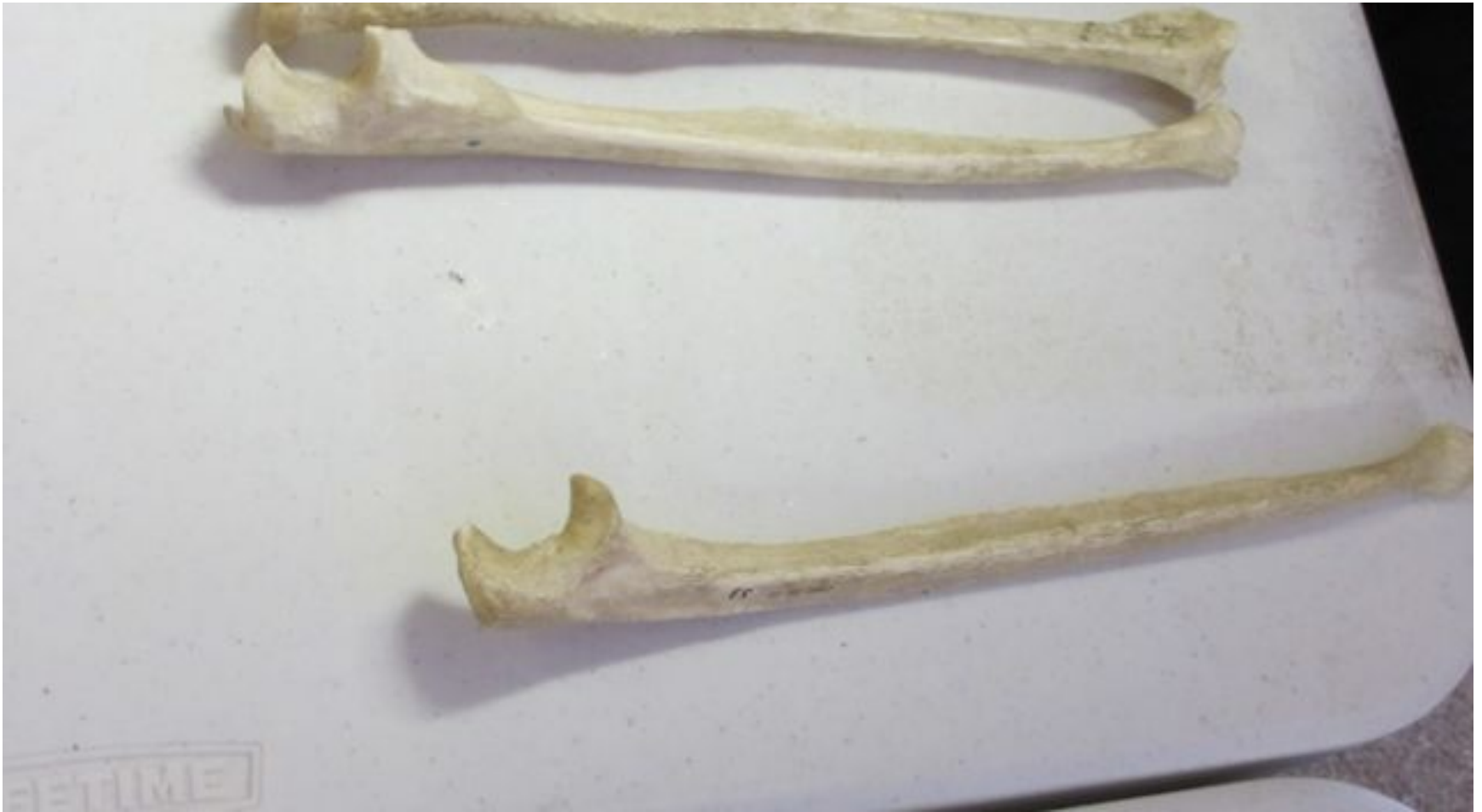

# Human humerus



# Human humerus and scapula



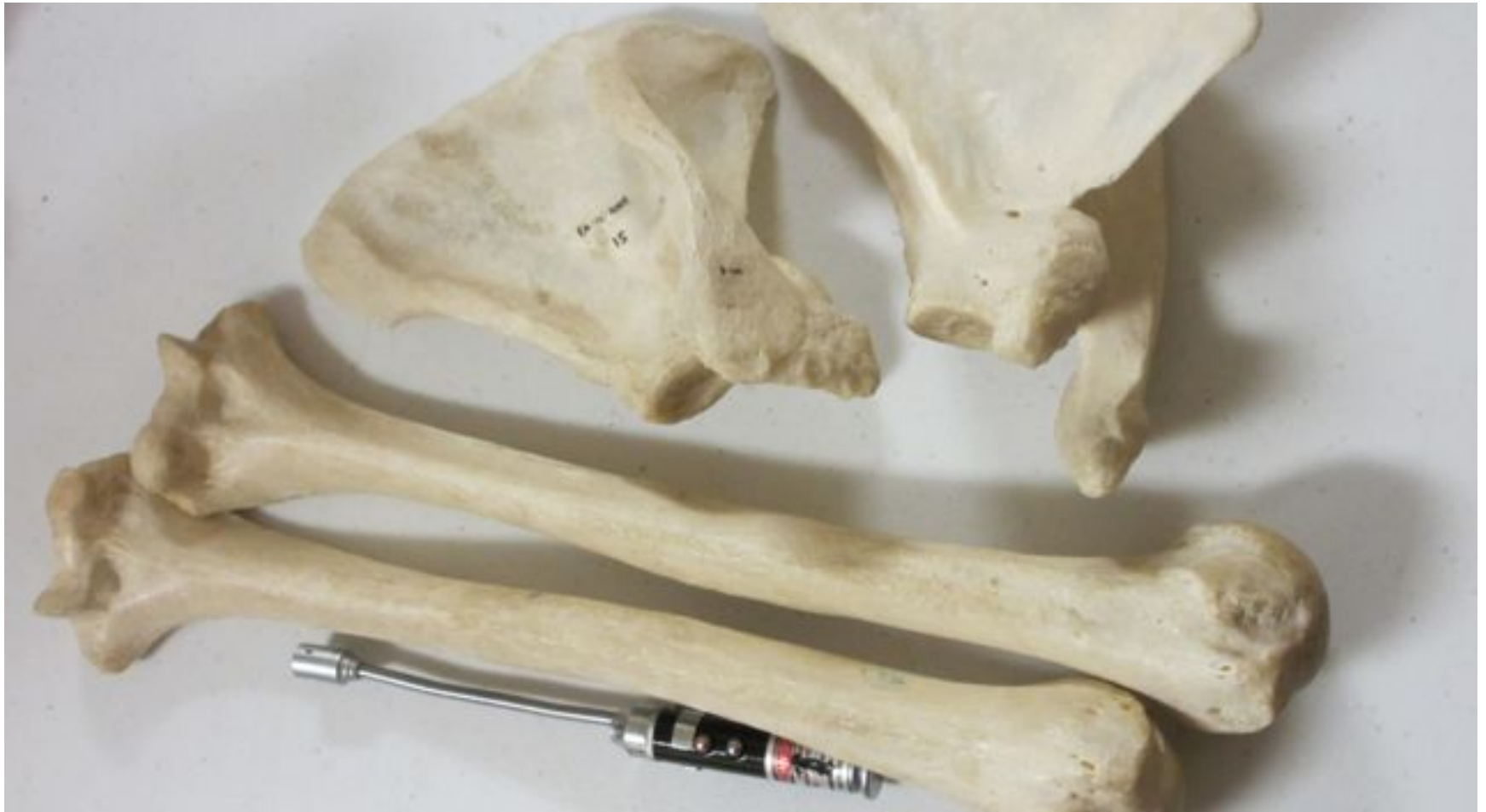

# Human Humerus and Scapula



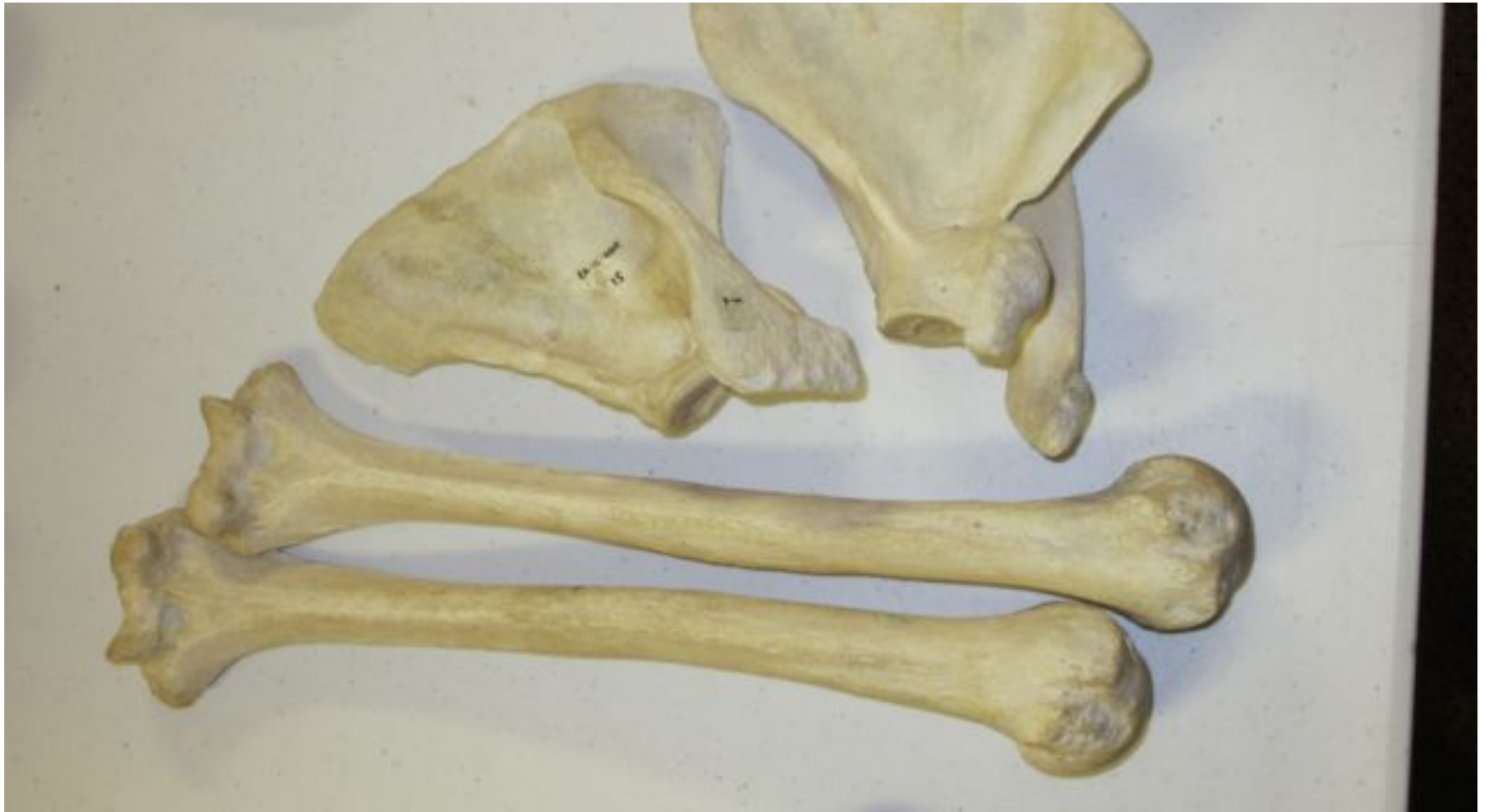

# Human sacrum





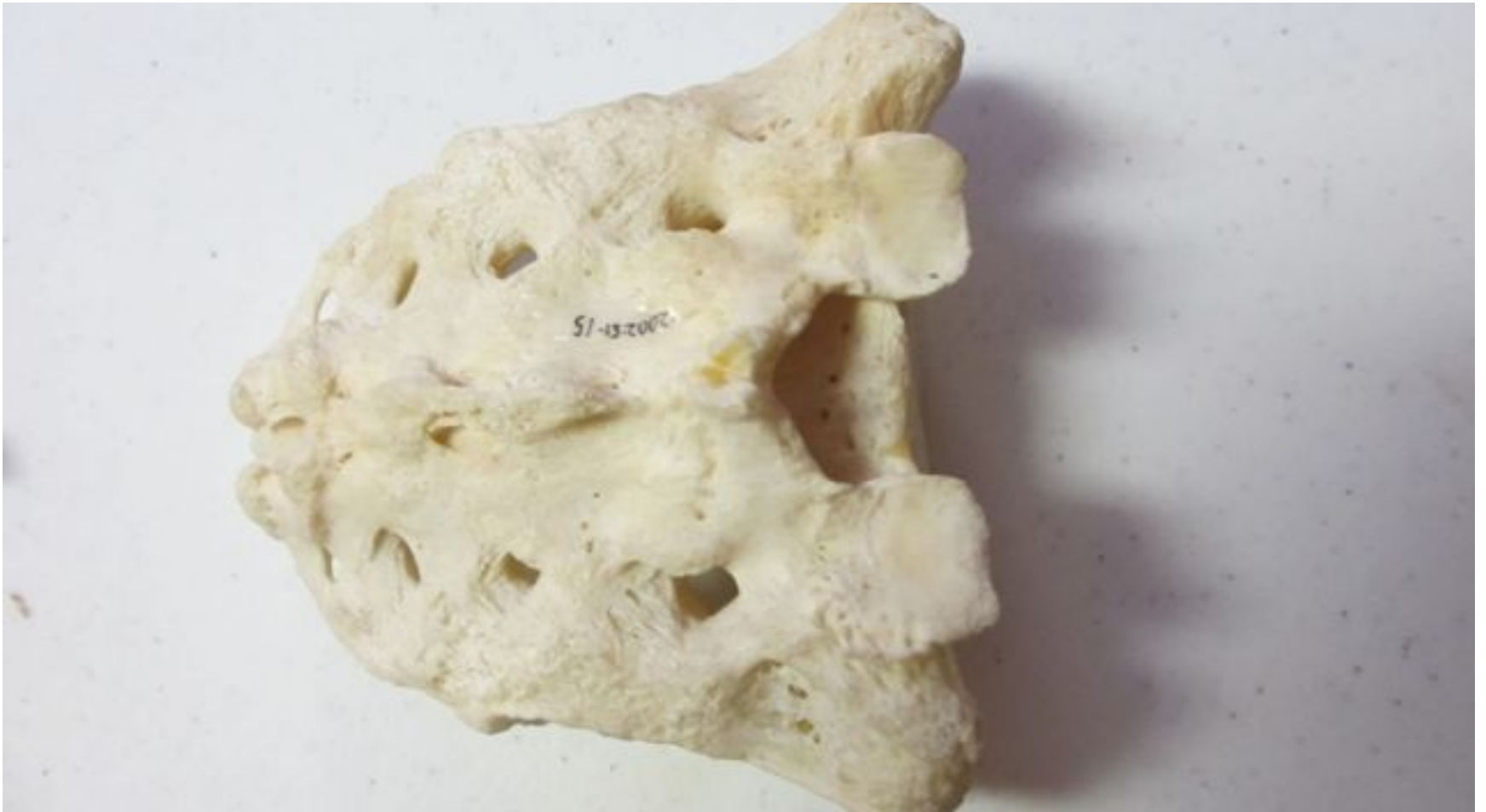

# 7 Year Old Sacrum (dry region)









# Human vertebrae

# Thoracic

## Thoracic Vertebrae and Ligaments

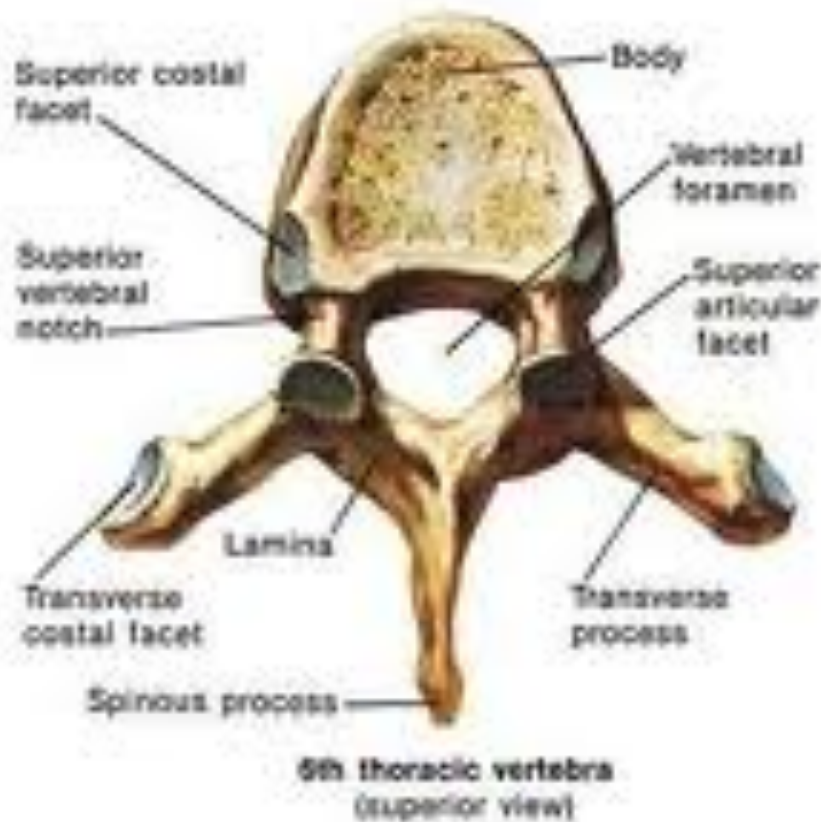

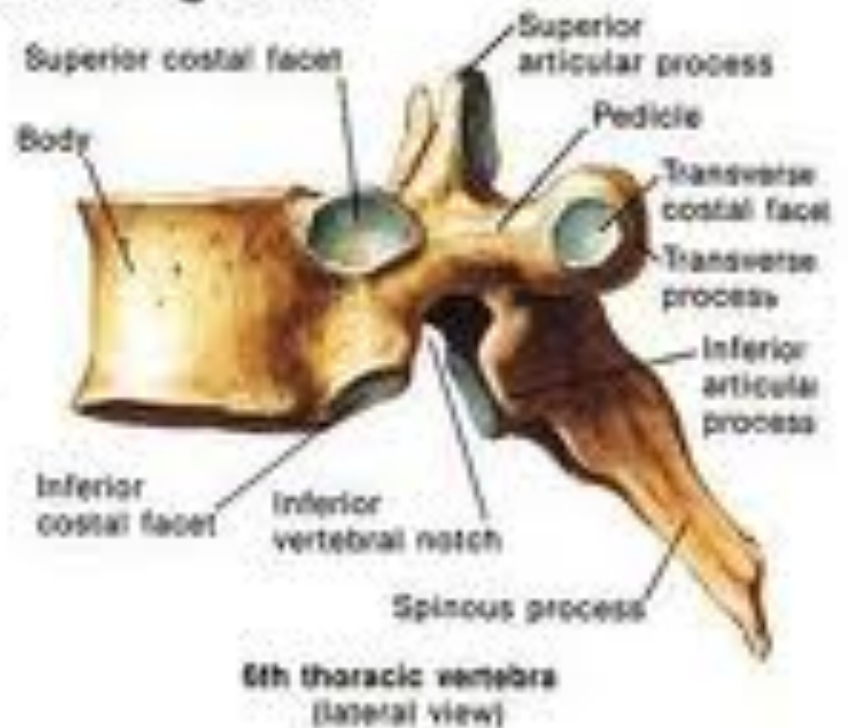

# Lumbar





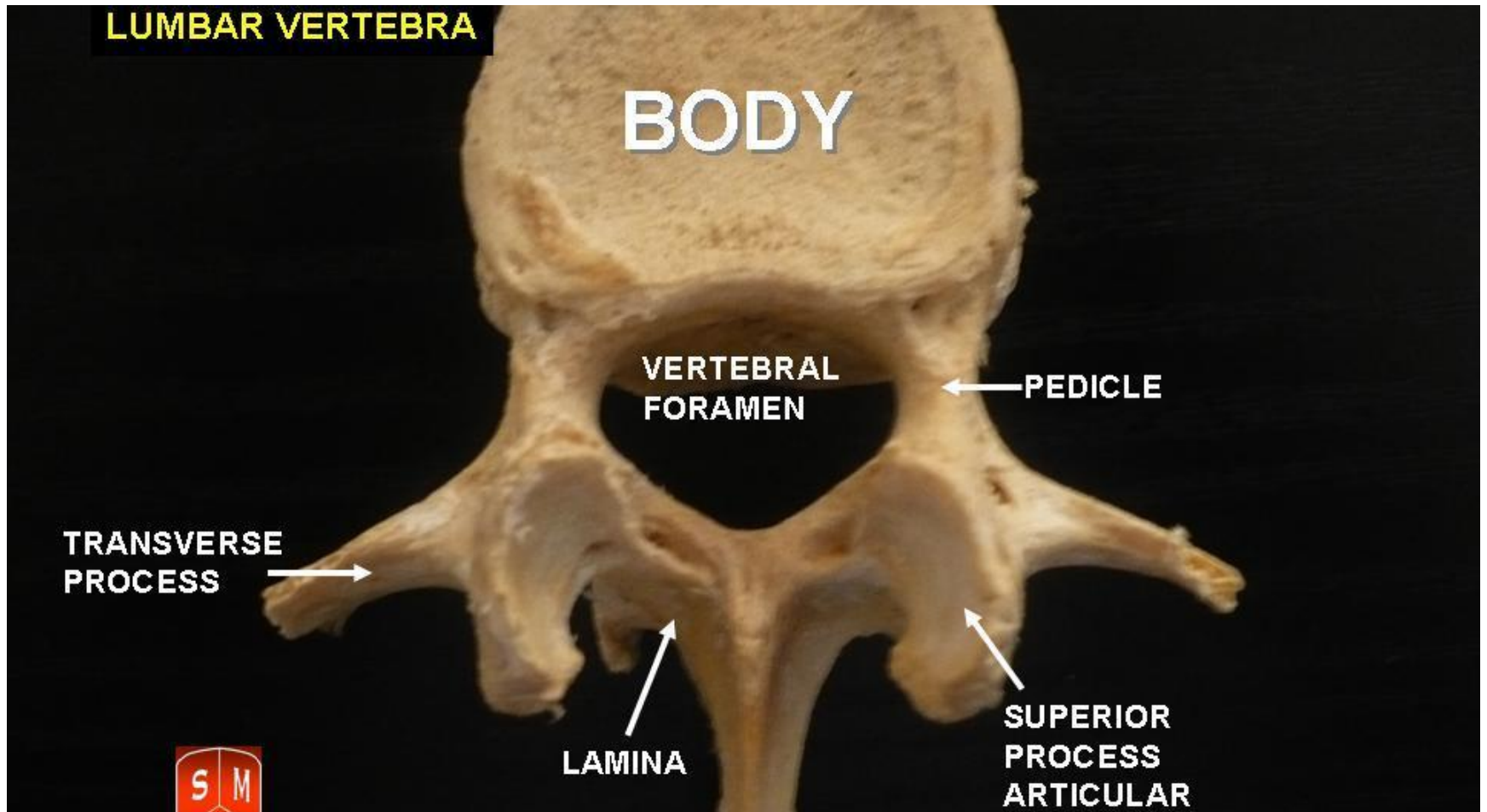

# Cervical

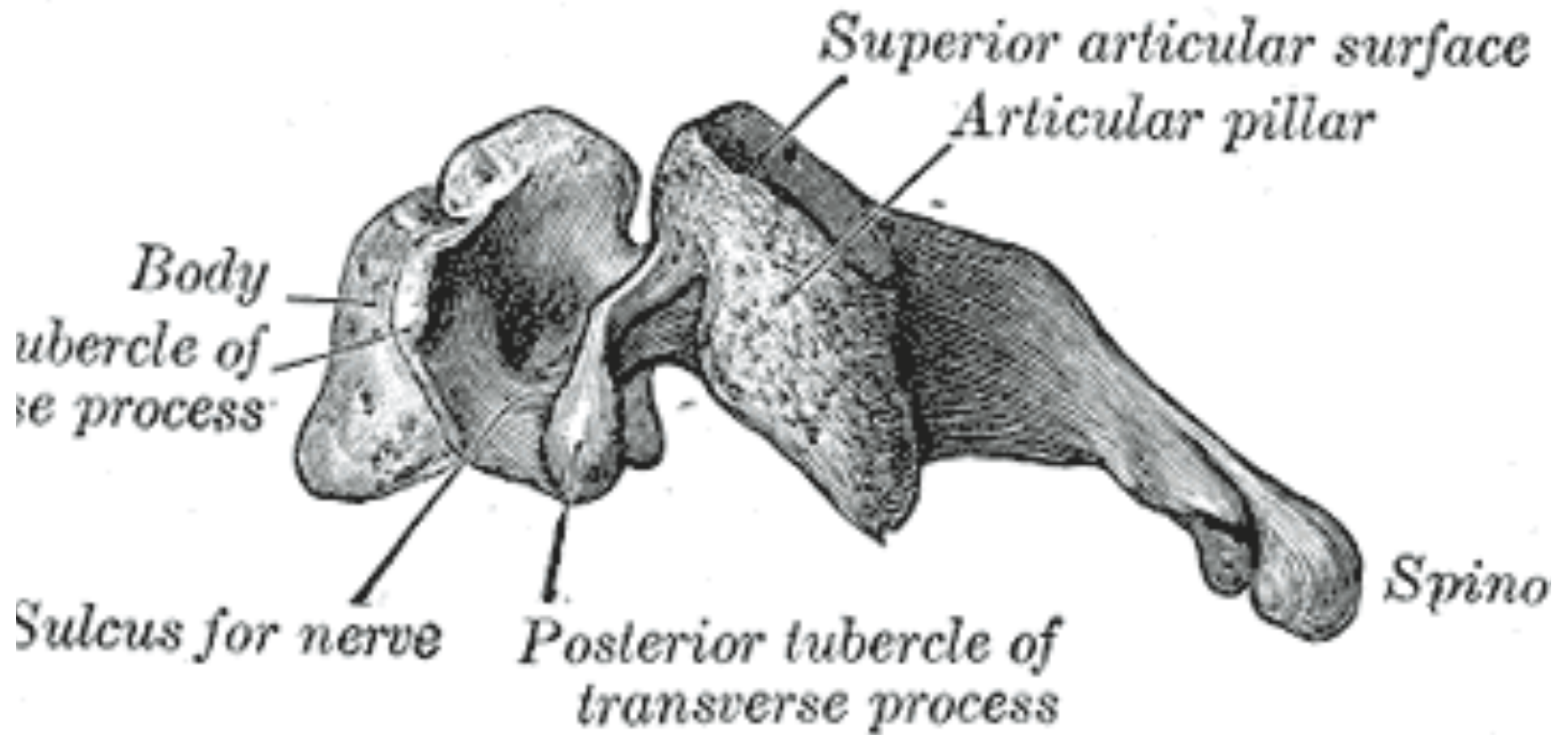

# Human vertebrae



# Human vertebrae



















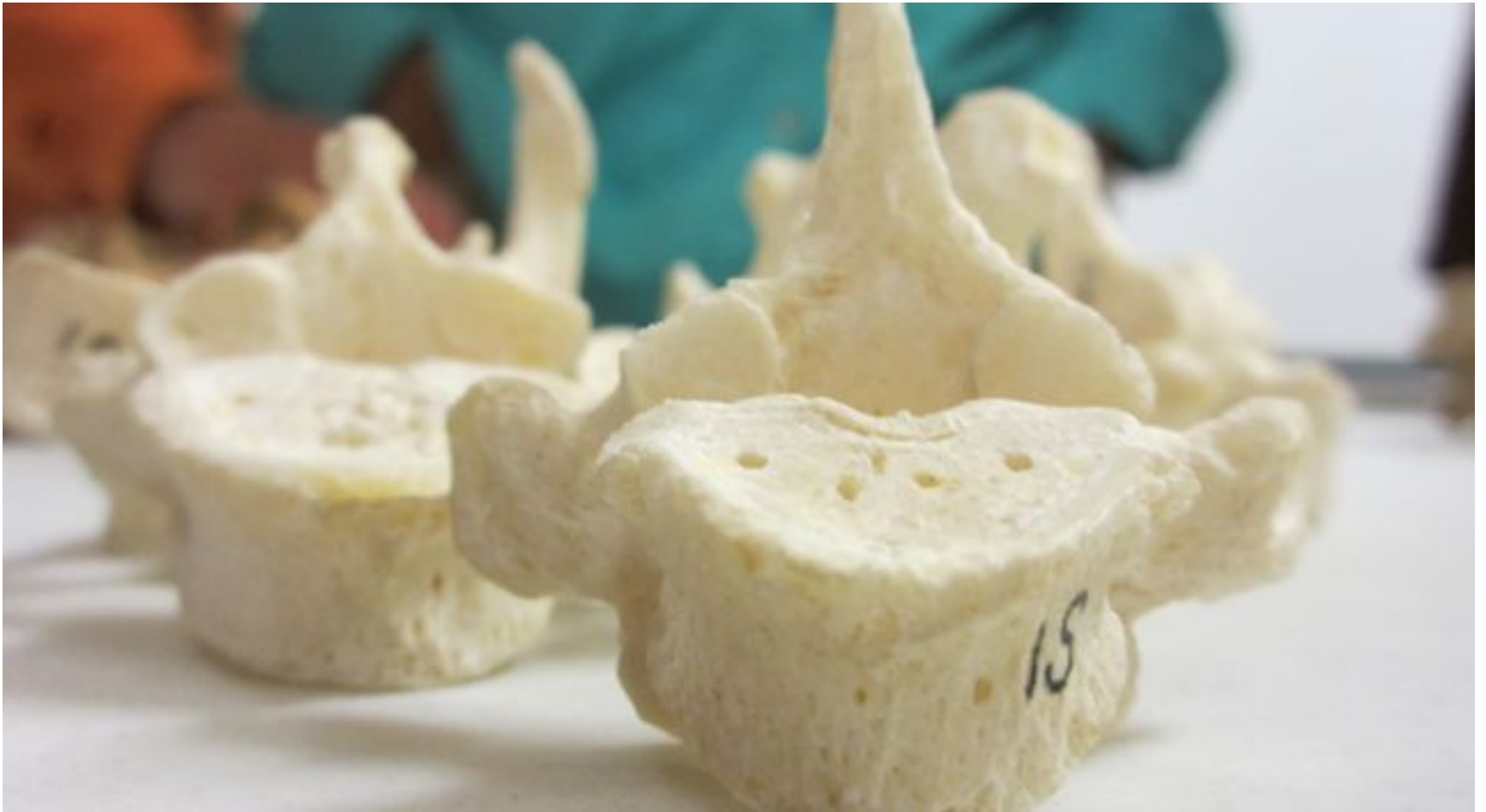

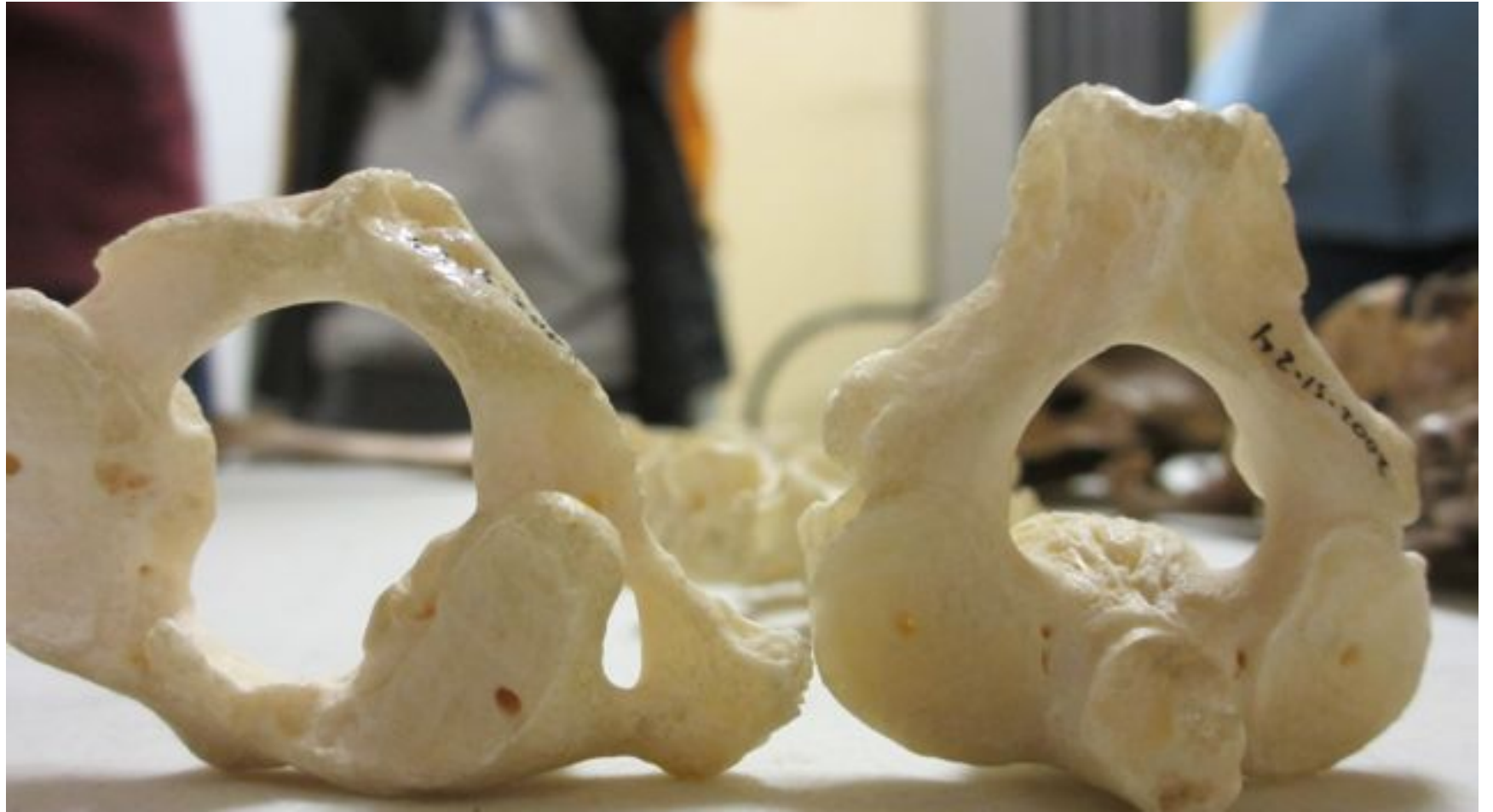

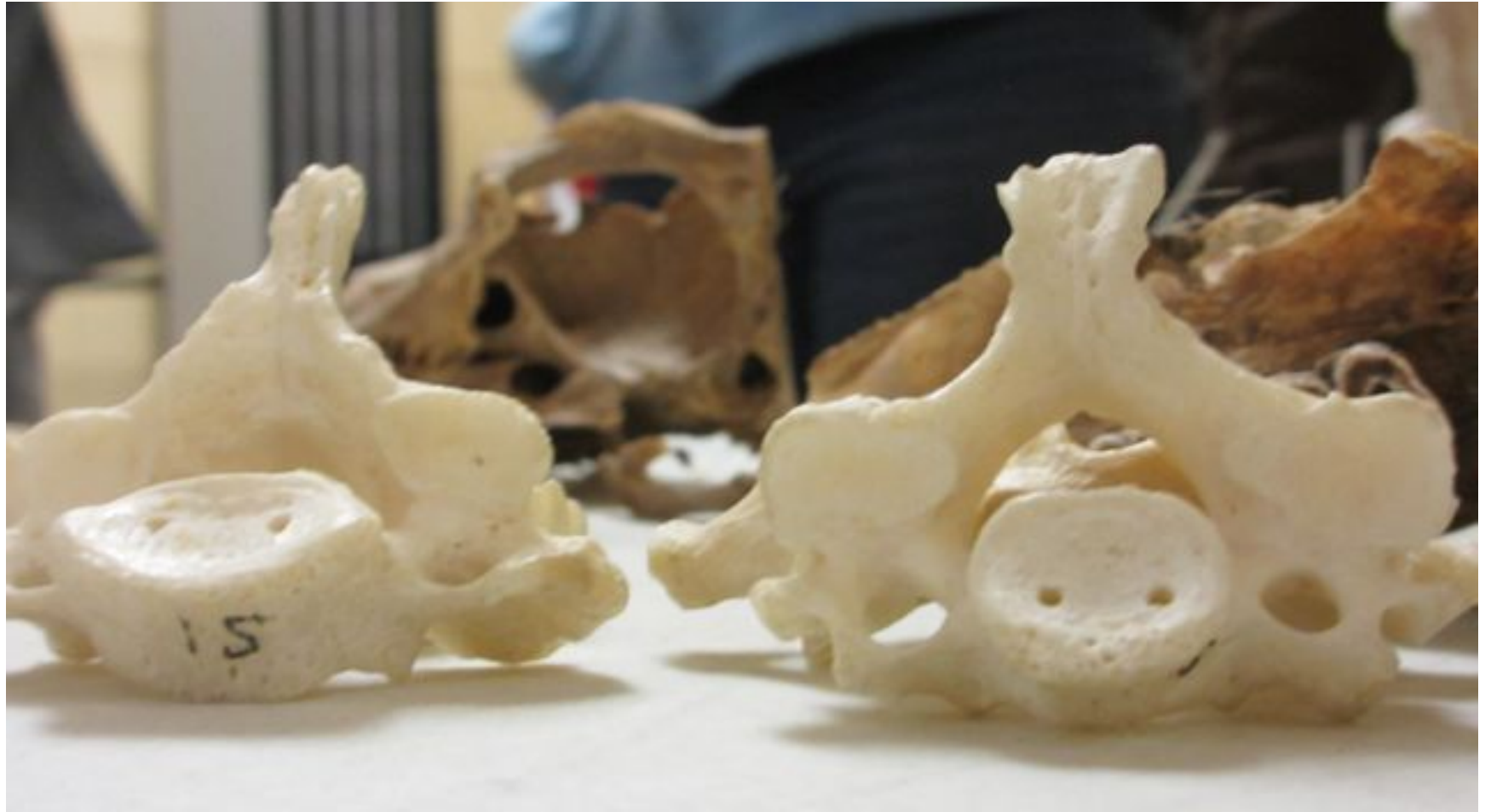

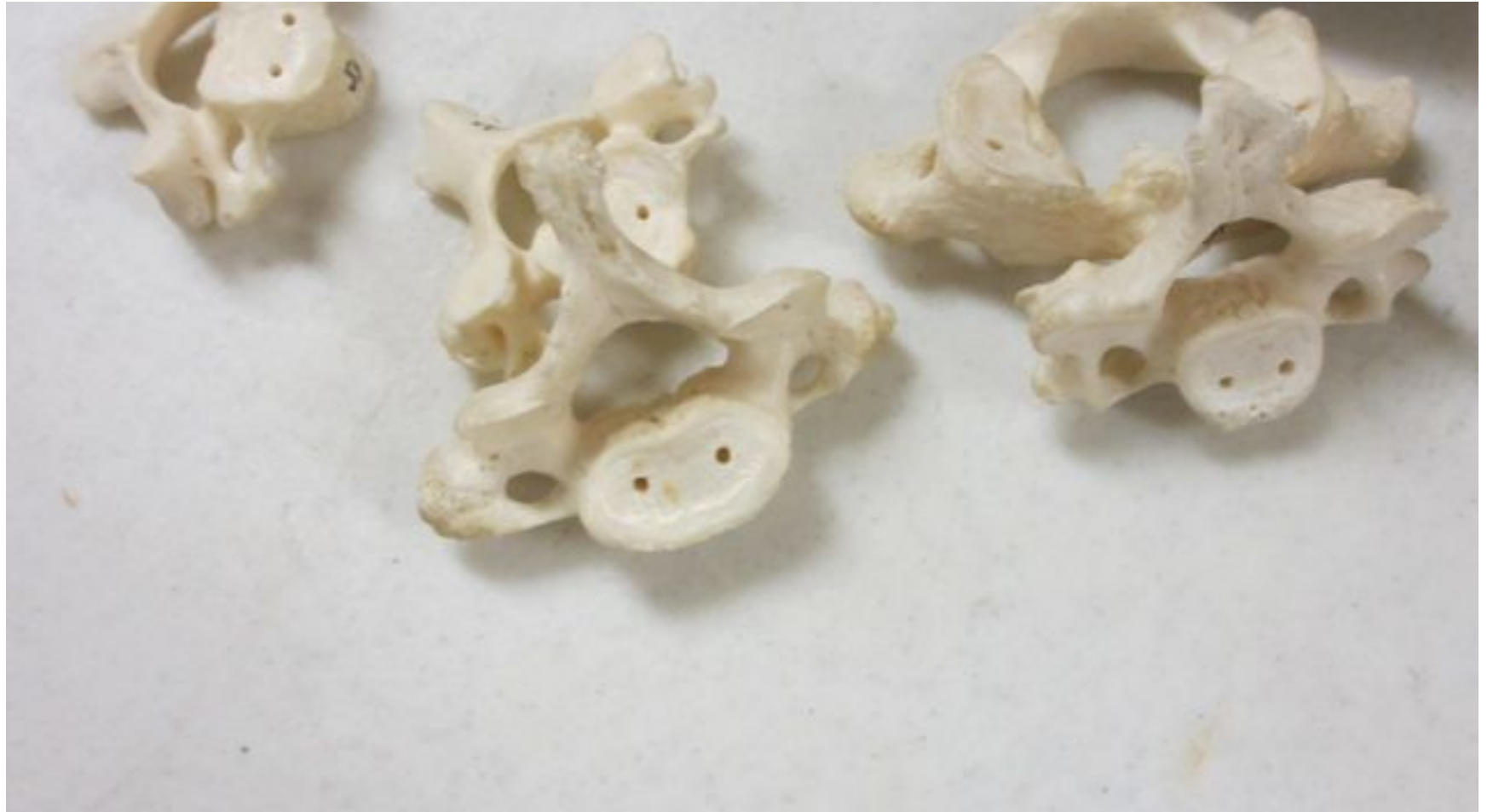

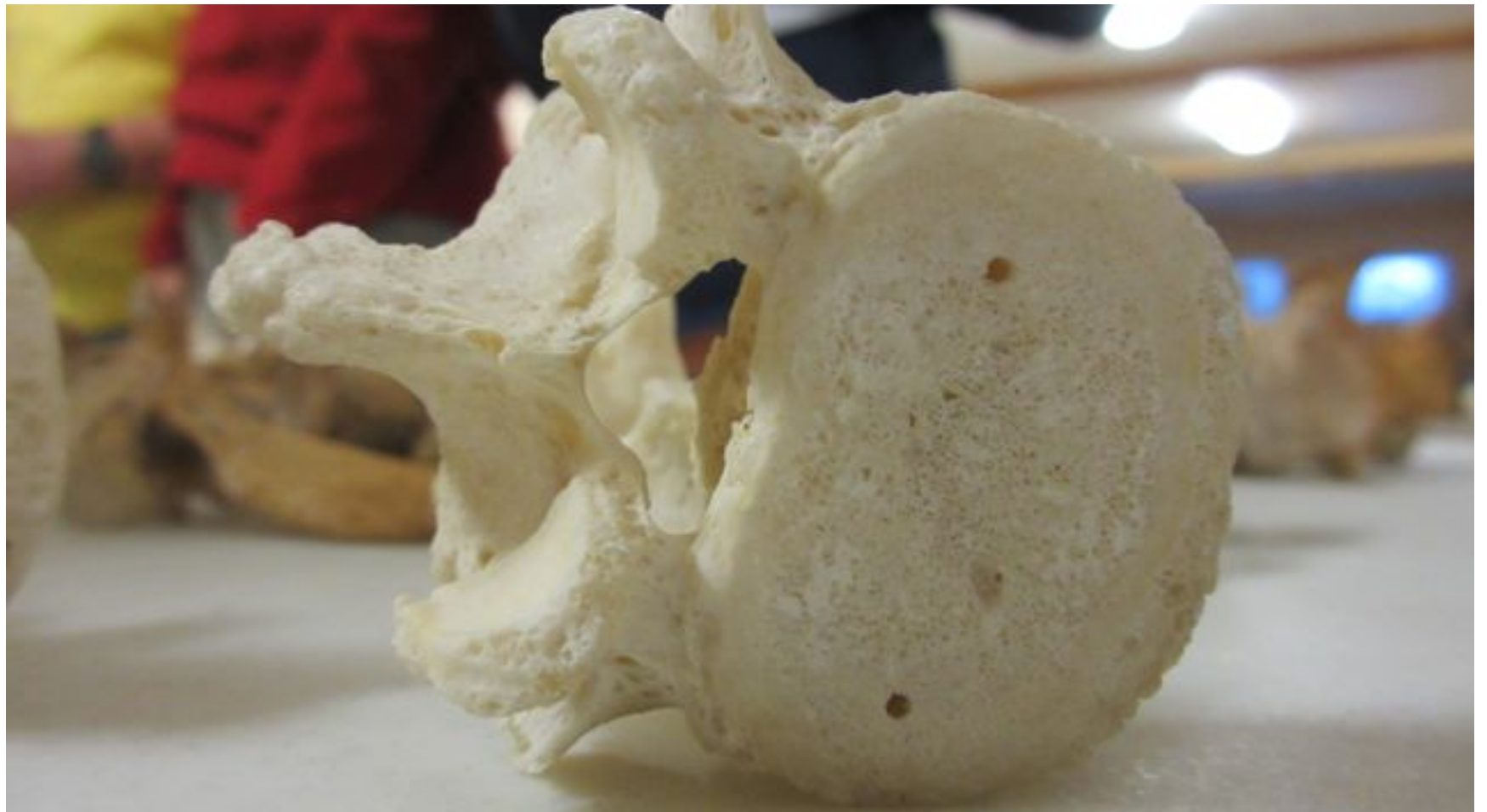

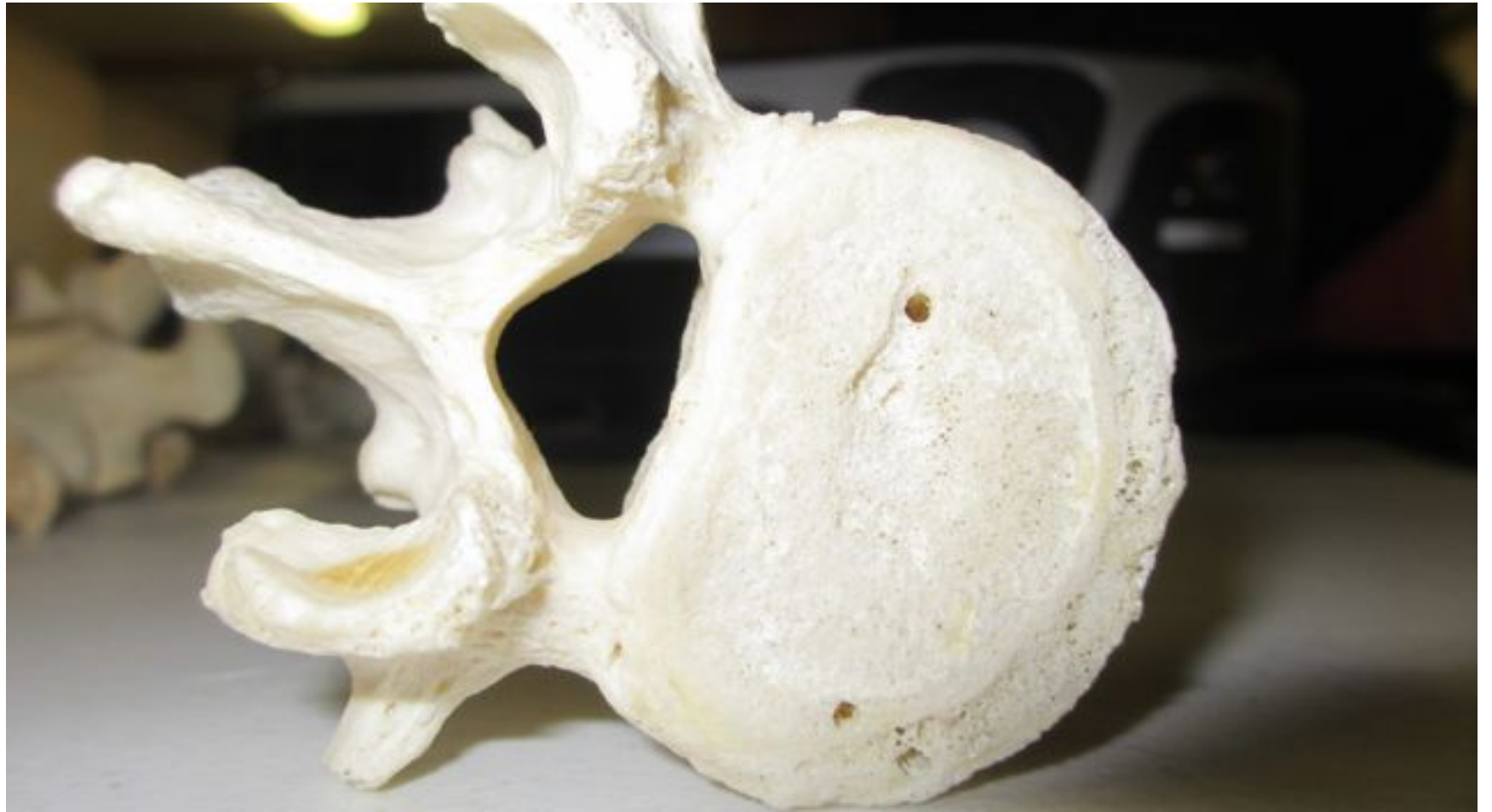

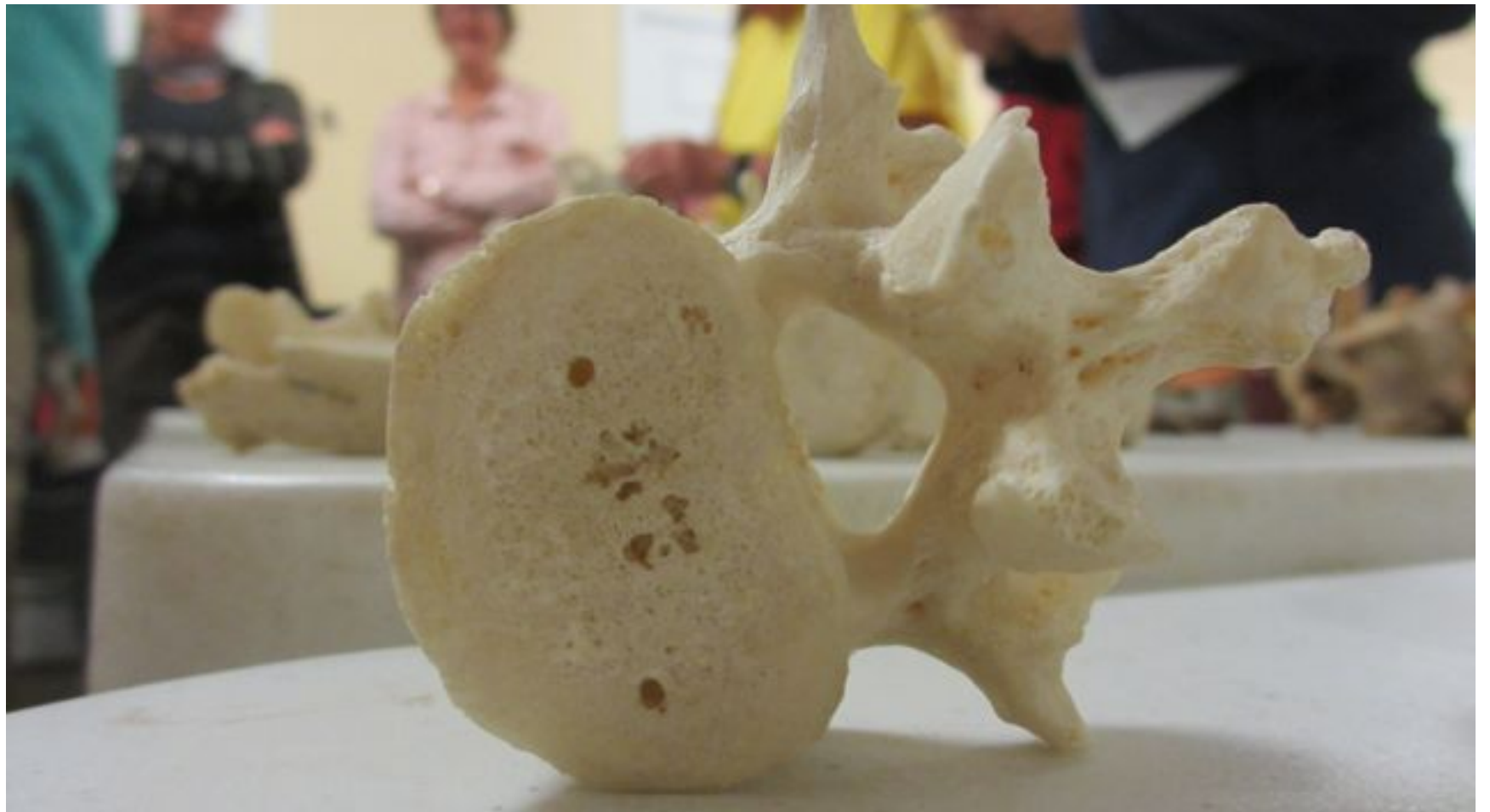

# Skull and Mandible





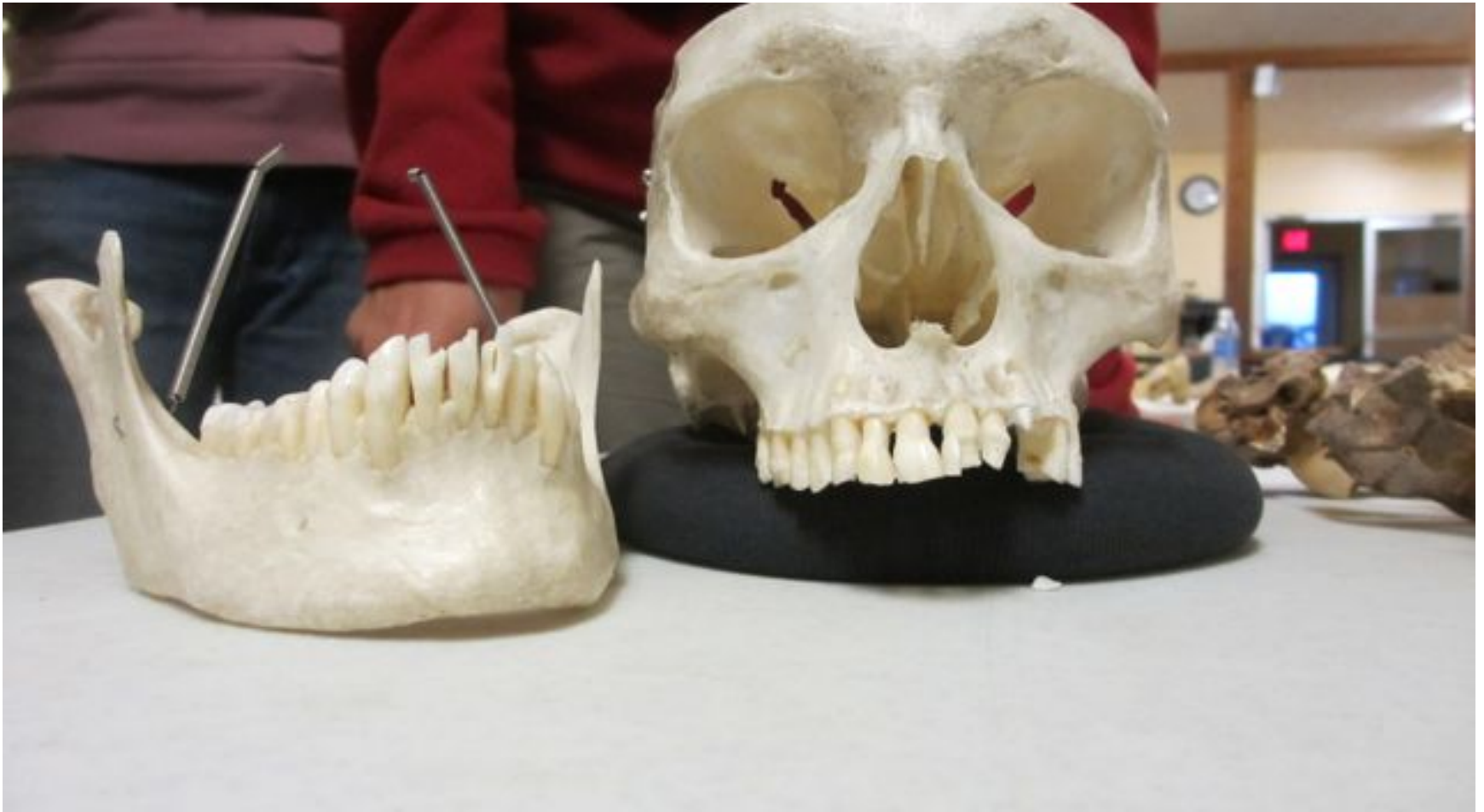

# Inside of skull









# Child



# Infant





# Mummified bear vs. Human

## Bear on left

